

Female Dicephalus Twins

Amin El-Gohary M*

Department of Pediatric Surgery, Burjeel Hospital, Abu Dhabi, UAE



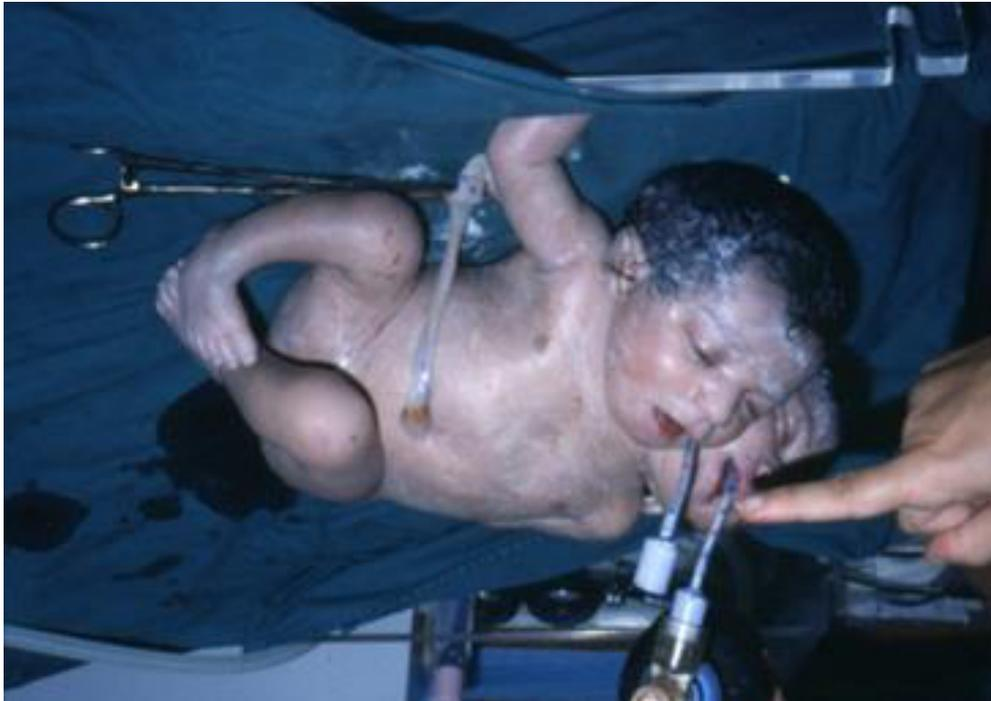

Figure 1: Female Dicephalus Twins

Female dicephalus twins diagnosed antenatally and delivered on 14 January 1991 by CS were the second pregnancy of a 29-year-old mother. Both required ventilation soon after birth (Figure 1) and died 4 hours later. The parents refused a post-mortem examination.

*Corresponding author: Amin El-Gohary M, FRCS, Professor of Pediatric Surgery, Burjeel Hospital, Abu Dhabi, UAE, Tel: 971506225532; E-mail: amingoh@gmail.com

Received February 18, 2015; Accepted February 20, 2015; Published February 25, 2015

Citation: El-Gohary AM (2015) Thoraco-Omphalopagus Twins. Gen Med (Los Angel) 3: i104. doi:[10.4172/2327-5146.1000i104](https://doi.org/10.4172/2327-5146.1000i104)

Copyright: © 2015 El-Gohary AM. This is an open-access article distributed under the terms of the Creative Commons Attribution License, which permits unrestricted use, distribution, and reproduction in any medium, provided the original author and source are credited.