

Open Access

Occult Node Metastasis in Early Tongue Squamous Cell Carcinoma

Qi-Gen Fang*

Department of Oro Maxillofacial-Head and Neck Surgery, School of Stomatology, China

Abstract

Tongue squamous cell carcinoma was the most common malignancy in oral cavity, the management of clinically negative neck nodes (N0) remains controversial. From 2005 to 2012, patients with cT1-2N0 tongue SCC were included in this study, On univariate and multivariate analysis of RFS, tobacco, tumor stage, neck stage and differentiation were significantly associated with recurrences. On univariate analysis of DSS, tobacco and differentiation were associated with recurrence, but on multivariate analysis, tumor differentiation was the only significant factor with disease-caused death. Neck occult metastasis was not common in early tongue cancer, tumor differentiation was the most important prognostic factor.

Keywords: Prognostic factor; Oral cancer; Occult metastasis; Tongue cancer

Introduction

The presence of neck metastasis was the most important prognostic factor in head and neck cancer [1,2], successful management of neck disease was considered one of the most important aspects of treatment. However, huge controversy existed regarding the treatment of the neck in patients with cT1-2N0 tongue cancer [3-6]. In this study, we aimed to evaluate the role of Selective Neck Dissection (SND) in early tongue Squamous Cell Carcinoma (SCC).

Patients and Methods

China Medical University Review Board had approved our retrospective chart review.

From 2005 to 2012, patients with cT1-2N0 tongue SCC were included in this study, all of their medical records were reviewed. Kaplan-Meier method and Cox model were used to analyze the Recurrence-Free Survival (RFS) rate and Disease-Specific Survival (DSS) rate (Figures 1-6). Statistical analysis was conducted by SPSS 13.0. A P<0.05 was considered significant.

Results

142 patients were treated for cT1-2N0 tongue SCC, but 25 patients were lost to follow-up, therefore our study consisted of 117

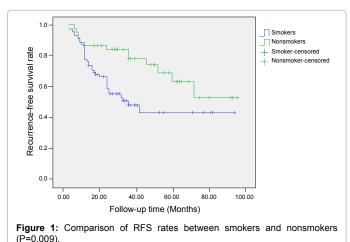

patients (74 male and 43 female), the mean age was 56.6 (range: 22-94) years. 72 (61.5%) patients had a history of tobacco use, and 36 (30.8%) patients had a history of alcohol consumption. 26 tumor were classified as T1 according to UICC 2002, 91 tumors as T2. 67 tumors were well differentiated, 27 tumors were moderately differentiated, and 23 tumors were poorly differentiated. 16 patients were proven pathologically neck node involved. 47 patients had recurrences (30 locally and 17 regionally). 26 patients died of disease, and the mean follow up time was 40.8 (range: 7-96) months.

On univariate and multivariate analysis of RFS, tobacco, tumor stage, neck stage and differentiation were significantly associated with recurrences. On univariate analysis of DSS, tobacco and differentiation were associated with recurrence, but on multivariate analysis, tumor differentiation was the only significant factor with disease-caused death.

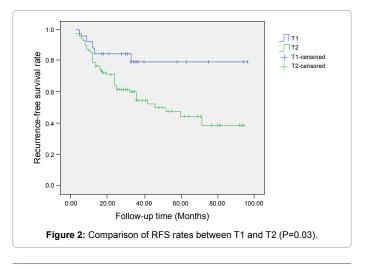

*Corresponding author: Qi-Gen Fang, Department of Oro Maxillofacial-Head and Neck Surgery, School of Stomatology, China Medical University, No. 117, Nanjing North Street, Heping District, 110002, Shenyang, Liaoning, People's Republic of China, E-mail: qigenfang527@163.com

Received April 10, 2013; Accepted June 14, 2013; Published June 21, 2013

Citation: Qi-Gen F (2013) Occult Node Metastasis in Early Tongue Squamous Cell Carcinoma. Anaplastology S6: 001. doi:10.4172/2161-1173.S6-001

Copyright: © 2013 Qi-Gen F. This is an open-access article distributed under the terms of the Creative Commons Attribution License, which permits unrestricted use, distribution, and reproduction in any medium, provided the original author and source are credited.

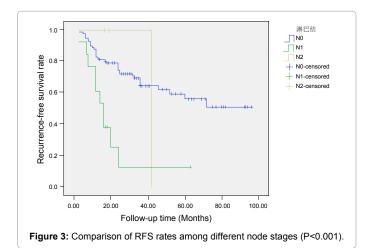

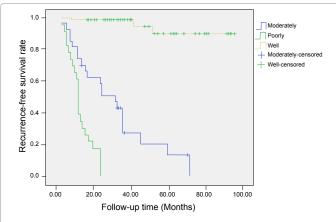

Figure 4: Comparison of RFS rates among different tumor differentiation (P<0.001).

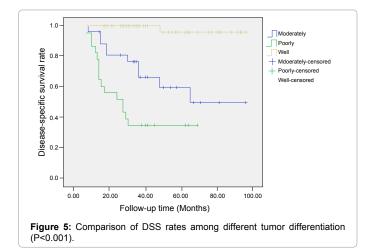

Discussions

Anaplastology

Neck nodal involved can decrease the survival by 50% [7], obviously SND is necessary for patients with clinically positive nodes. However, what can we do in patients with early tongue SCC and clinically N0 neck? The previous investigators [8] suggested if the incidence of occult metastasis greater than 20%, SND was urged. But we must view the cancer of the tongue as a separate entity as result of high nodal

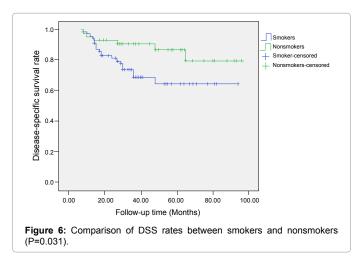

Page 2 of 3

metastasis. D'Cruz et al. [9] reported 37.5% of T1 lesions and 62.5 of T2 lesion were proved to be pathologically positive nodal metastasis.

Two random control trials had been conducted on cT1-2N0 tongue cancers. Fakih et al. [10] compared radial neck dissection with observation on tongue T1 and T2 lesions, the investigators found between the two groups, no significant survival rate difference was found, however, the authors reported patients would have lower rates of metastasis neck if the depth of tumor was less than 4 mm; a similar study was applied in Yuen et al. [11], this study consisted of supraomohyoid neck dissection group and observation group, the authors viewed whether there was a neck recurrence by ultrasonographic and clinical examinations, as a result, there were also no signicant survival differences between the two groups. However, these two researches might be restricted by their limited sample number and methodology flaws.

In current study, we found the incidence of occult metastasis was 13.6%, which was apparently conflicted with other literature [12,13]. Vijayakumar et al. [12] reported the incidence of occult metastasis in early tongue cancers was 62.2%. This could be explained by the depth of most of tumors was less than 4mm. We could find occult regional metastases had a huge impact on recurrence survive. Therefore, Elective Neck Dissection (END) was advocated in general for most of early tongue cancers, but not for very superficial tumors. Also, END could help enable the accurate neck stage, it may benefit to better selection of patients who need postoperative adjusted therapy. Moreover, we detected another poor prognostic indicator was multiple levels of nodal involvement in most patients. Similar with what Vijayakumar et al. [12] reported, most of the involved lymph nodes were found to locate to level I, II, III, level IV was involved in less than 10% patients. However, it might be inadequate if supra-omohyoid neck dissection was done. In our follow up, 17 patients had regional recurrences, most of them occurred in pathologically positive neck.

Sentinel Lymph Node Biopsy (SLNB) may help to make a decision whether a END was needed. Ross et al. [14] performed 57 SLNBs in 48 patients with cN0 neck status and described 35% of the patients were upstaged, the rest were staged as sentinel lymph node negative. In these negative patients, only 1 patient occurred neck recurrence after a mean follow-up time of 18 months, this study showed the high sensitivity of SLNB. Similarity, Civantos et al. [15] performed SLNB on 140 cT1-2 patients, and the authors reported this technique predicted a histologically negative neck in more than 90% patients correctly.

References

- Fang QG, Shi S, Li ZN, Zhang X, Liu FY, et al. (2013) Squamous cell carcinoma of the buccal mucosa: analysis of clinical presentation, outcome and prognostic factors. MolClinOncol 1: 531-534
- Sano D, Myers JN (2007) Metastasis of squamous cell carcinoma of the oral tongue. Cancer Metastasis Rev 26: 645-662.
- Kowalski LP, Sanabria A (2007) Elective neck dissection in oral carcinoma: a critical review of the evidence. ActaOtorhinolaryngolltal27: 113-117.
- Lim YC, Koo BS, Lee JS, Choi EC (2006) Level V lymph node dissection in oral and oropharyngeal carcinoma patients with clinically node-positive neck: is it absolutely necessary? Laryngoscope 116: 1232-1235.
- Thiele OC, Seeberger R, Flechtenmacher C, Hofele C, Freier K (2012) The role of elective supraomohyoidal neck dissection in the treatment of early, nodenegative oral squamous cell carcinoma (OSCC): a retrospective analysis of 122 cases. J CraniomaxillofacSurg 40: 67-70.
- El-Naaj IA, Leiser Y, Sbveis M, Sabo E, Peled M (2011) Incidence of oral cancer occult metastasis and survival of T1-T2N0 oral cancer patients. J Oral MaxillofacSurg 69: 2674-2678.
- Shah J (1990) Cervical lymph node metastases: diagnostic, therapeutic, and prognostic implications. Oncology 4: 61-69.
- Weiss MH, Harrison LB, Isaacs RS (1994) Use of decision analysis in planning a management strategy for the stage N0 neck. Arch Otolaryngol Head Neck Surg 120: 699-702.

 D'Cruz AK, Siddachari RC, Walvekar RR, Pantvaidya GH, Chaukar DA, et al. (2009) Elective neck dissection for the management of the N0 neck in early cancer of the oral tongue: need for a randomized controlled trial. Head Neck 31: 618-624.

Page 3 of 3

- Fakih AR, Rao RS, Patel AR (1989) Prophylactic neck dissection in squamous cell carcinoma of oral tongue: a prospective randomized study. SeminSurgOncol 5: 327-330.
- Yuen AP, Ho CM, Chow TL, Tang LC, Cheung WY, et al. (2009) Prospective randomized study of selective neck dissection versus observation for N0 neck of early tongue carcinoma. Head Neck 31:765-772.
- Vijayakumar M, Burrah R, Sabitha KS, Nadimul H, Rajani BC (2011) To operate or not to operate N0 neck in early cancer of the tongue? A prospective study. Indian J SurgOncol 2: 172-175.
- Ganly I, Patel S, Shah J (2012)Early stage squamous cell cancer of the oral tongue: clinicopathologic features affecting outcome. Cancer 118:101-111.
- Ross G, Shoaib T, Soutar DS, Camilleri IG, Gray HW, et al. (2002)The use of sentinel node biopsy to upstage the clinically N0 neck in head and neck cancer. Arch Otolaryngol Head Neck Surg 128: 1287-1291.
- Civantos FJ, Zitsch RP, Schuller DE, Agrawal A, Smith RB, et al. (2010) Sentinel lymph node biopsy accurately stages the regional lymph nodes for T1-T2 oral squamous cell carcinoma: results of a prospective multi-institutional trial. J ClinOncol 28: 1395-1400.

This article was originally published in a special issue, Maxillofacial surgery handled by Editor(s). Dr. Laith Mahmoud Abdulhadi, University of Malaya, Malaysia.